

# PRACTICAL PATHOLOGY FOR PHARMACY STUDENTS

Section 4

## Tuberculoma of the Lung

Mass of tuberculous reaction with grayish yellow caseous material

Surrounding lung tissue

The other half of the mass



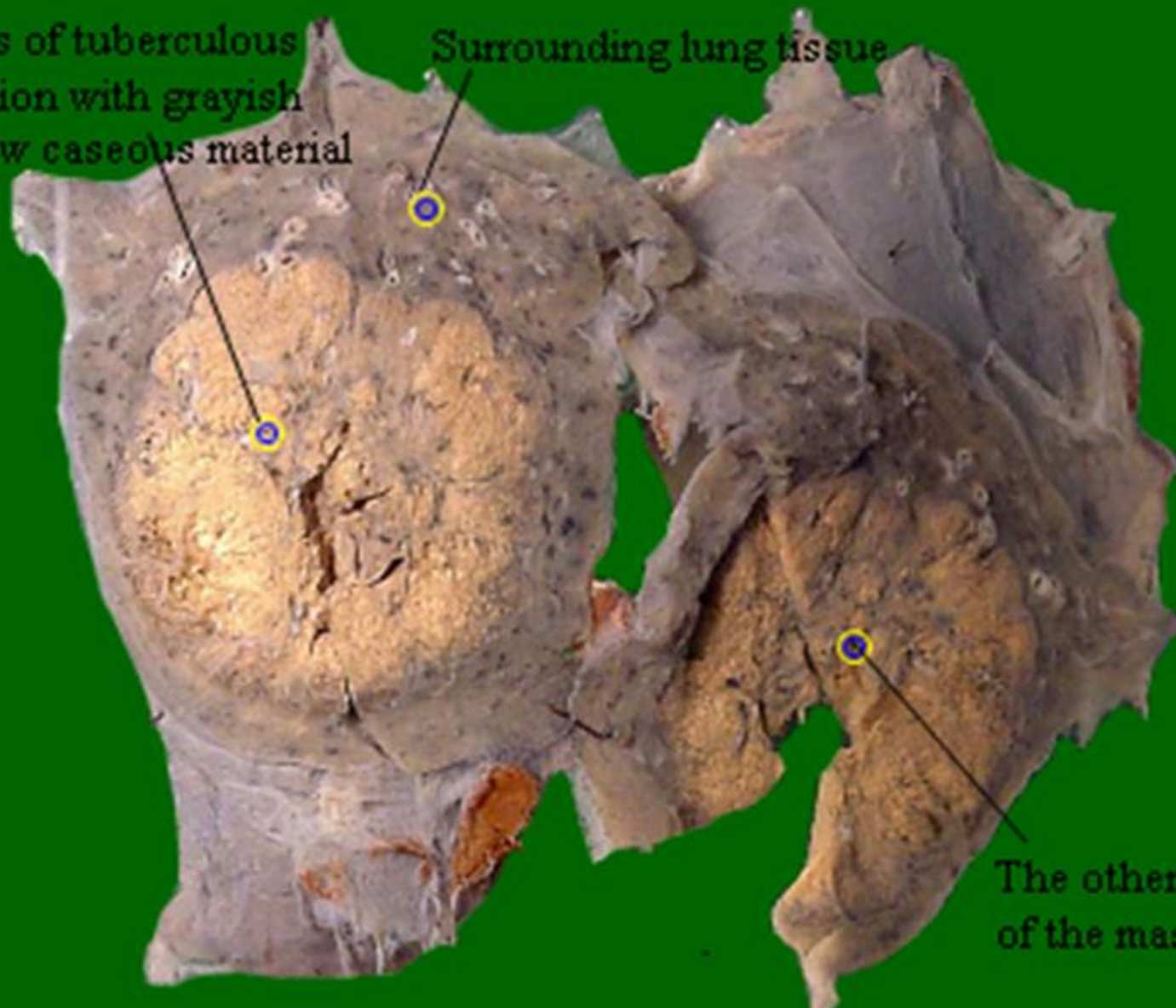

## Tuberculoma of the Lung



# Tuberculous Lymphadenitis

Grayish yellow friable cream-cheese like material (caseation) foci in cut surface of lymph nodes.

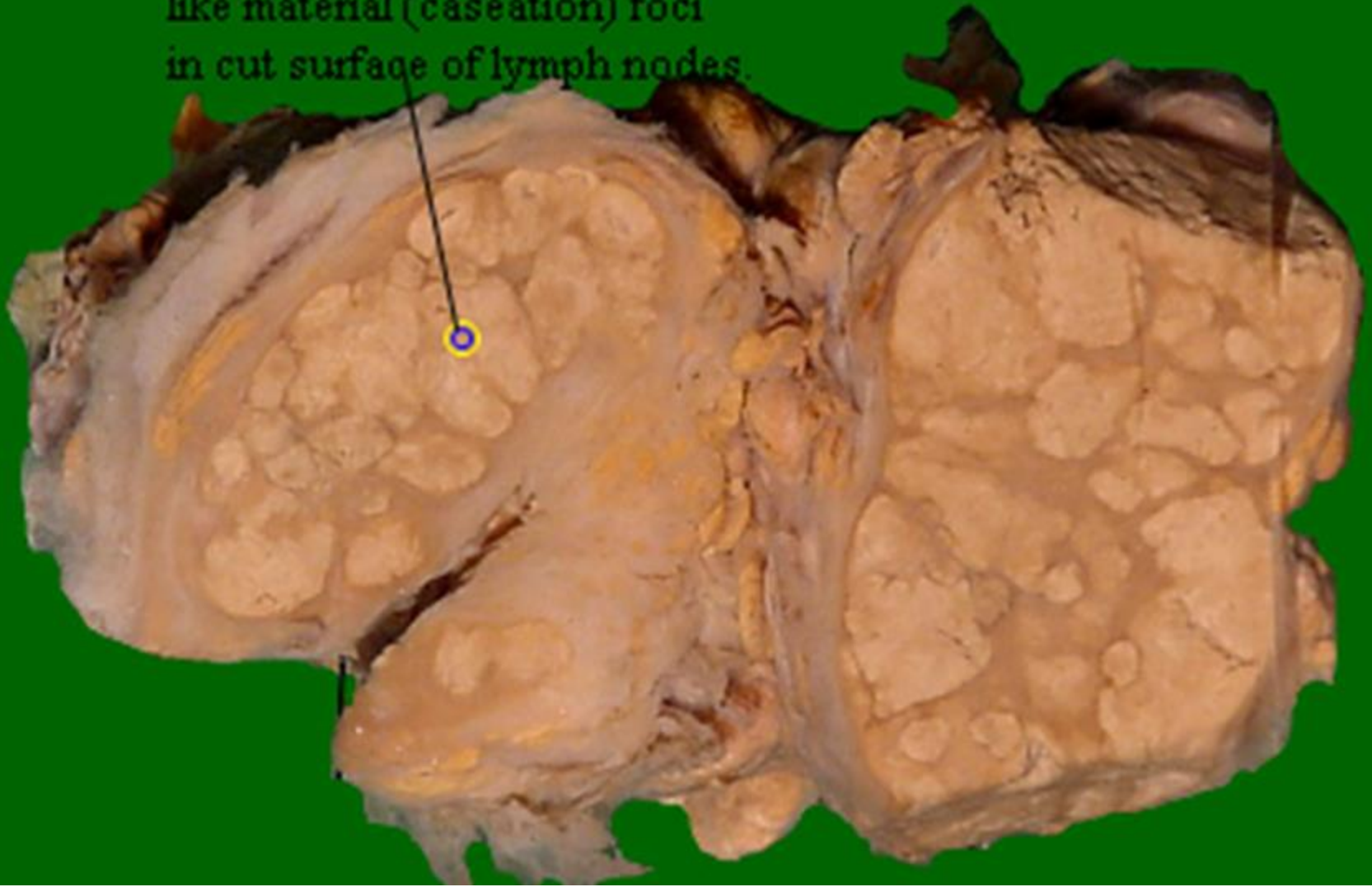

# Bilharzial periportal fibrosis



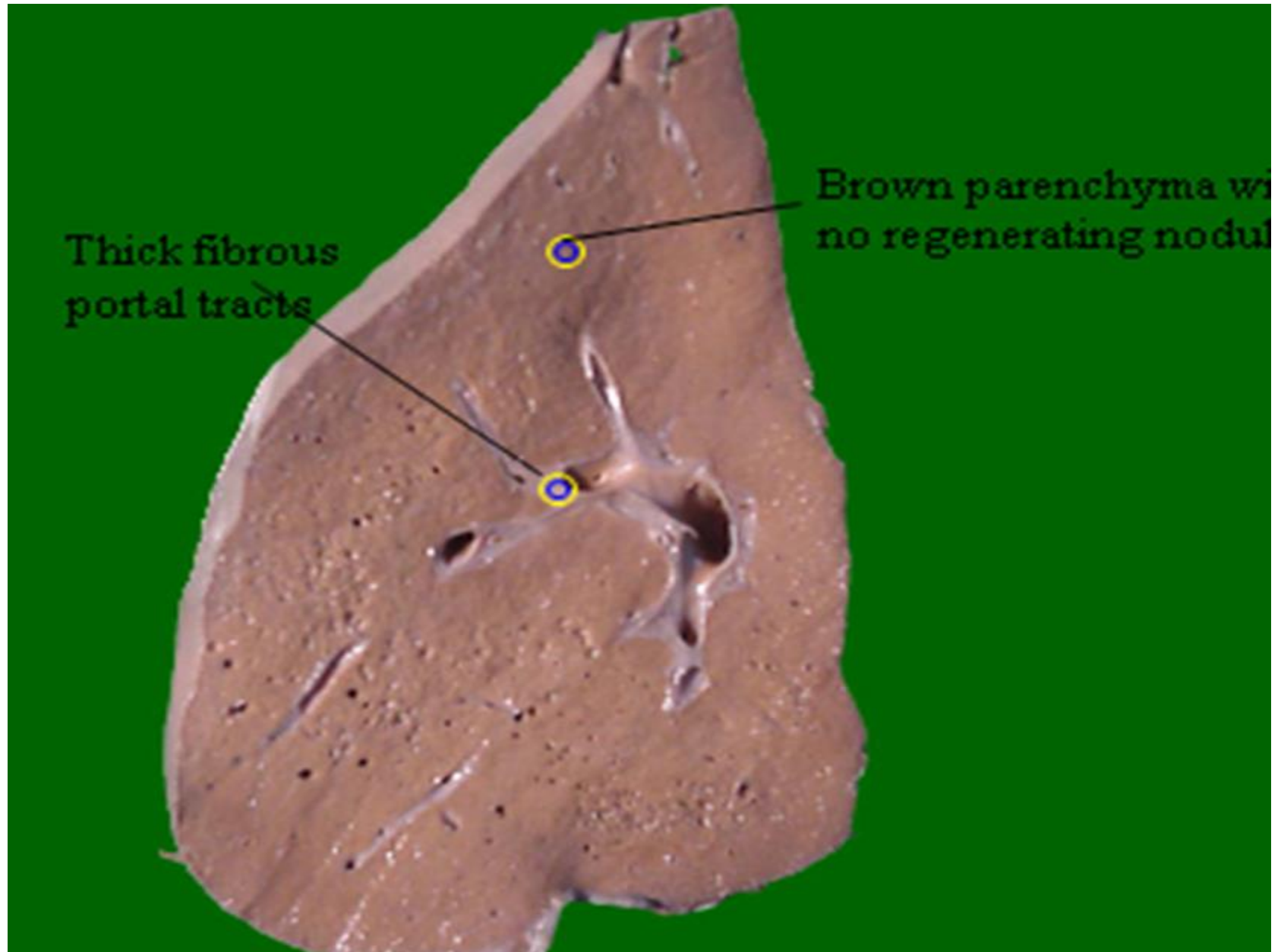

## Fibrocongestive Spleen (Mostly Bilharzias Splenomegaly)

Spleen enlarged with preserved shape  
and thick grayish white fibrous capsule

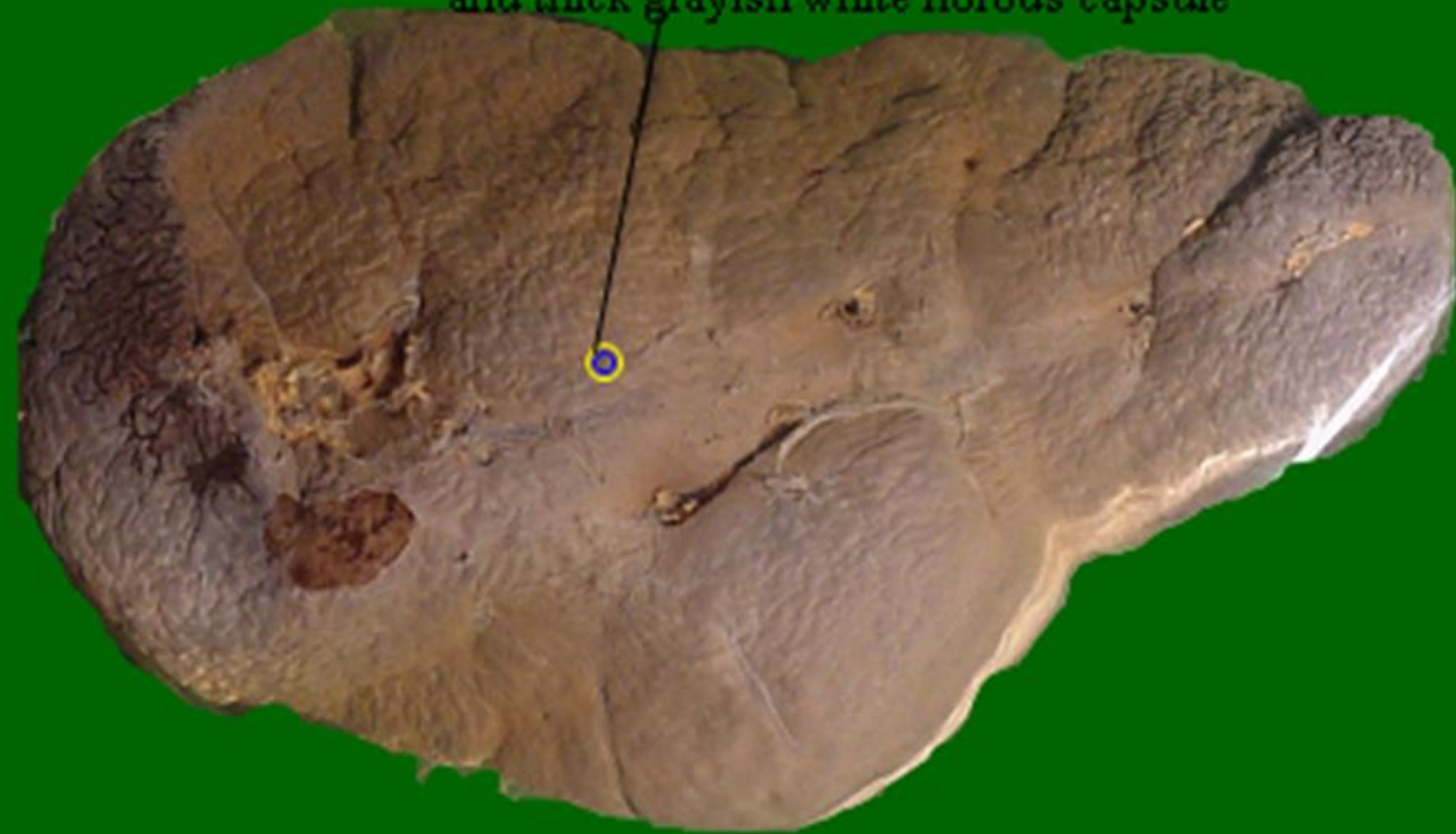

## Multiple Bilharzial Polypi of large Intestine



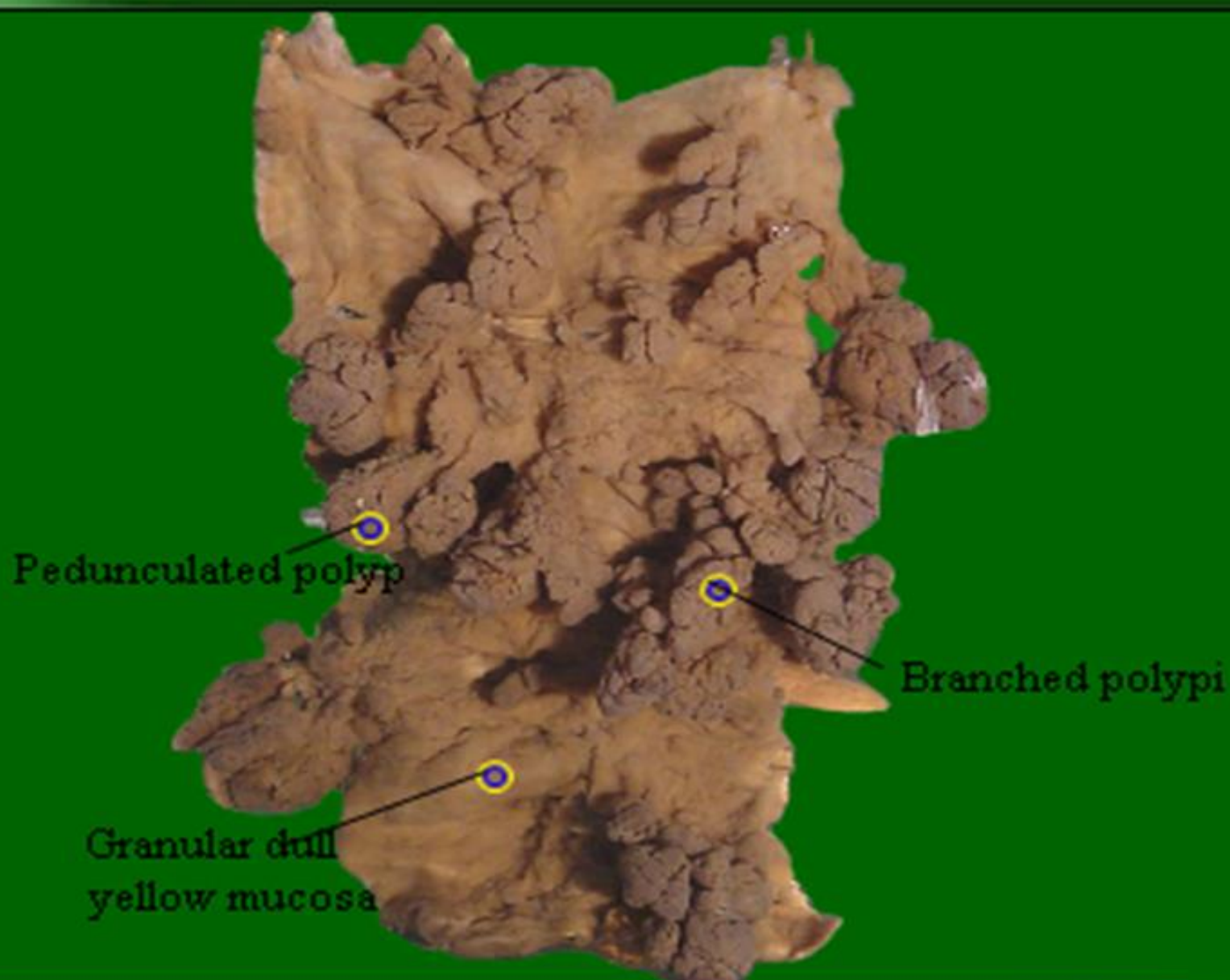

# Septicemic spleen





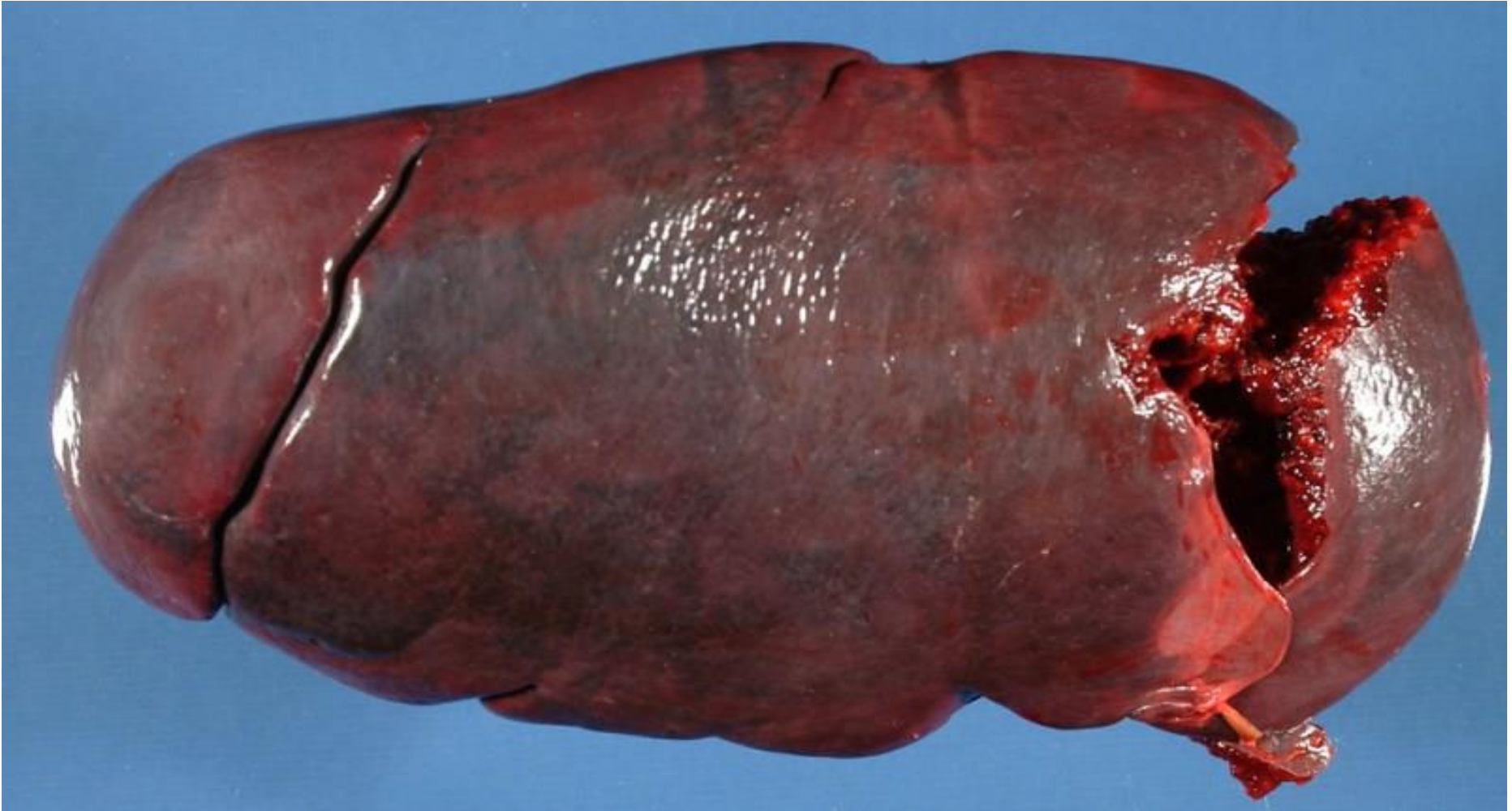

# Leprosy

